Colloidal Iron

Discoid Lupus Erythematosus

Pearls



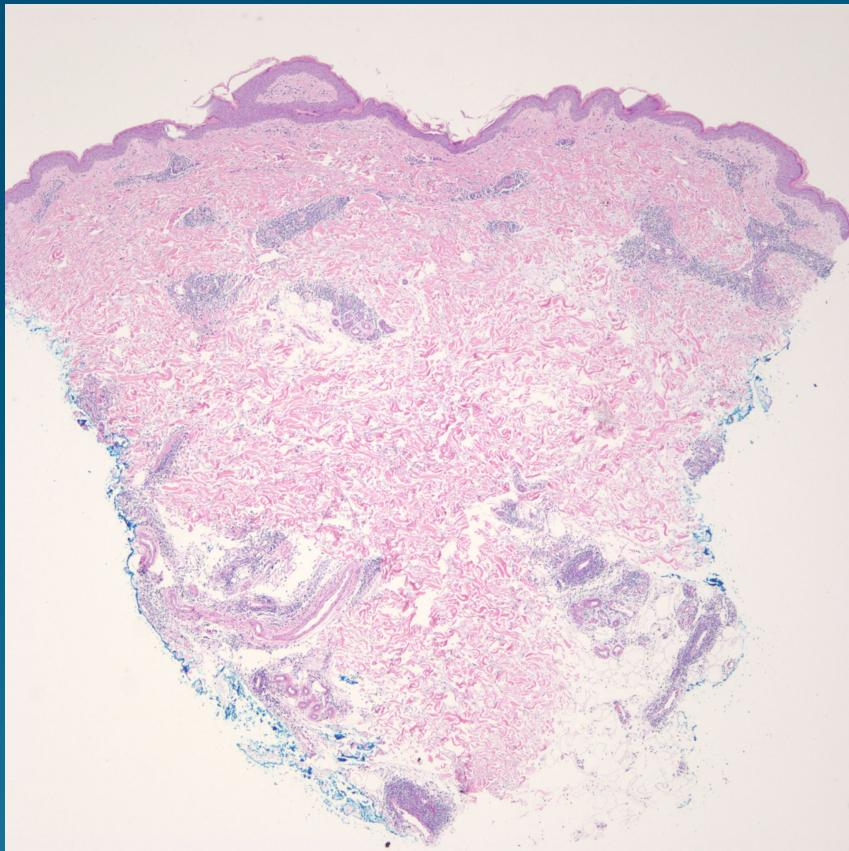

- Superficial and deep perivascular and periadnexal lymphocytic infiltrate
- Variable interface dermatitis
- Dermal mucinosis